Published in:

Society of Magnetic Resonance in Medicine Abstracts of the Second Annual Meeting San Francisco, California, 27-28 March 1993.

Magnetic Resonance in Medicine (Magn Reson Med) Volume 1, number 2 (June 1984), page 236.

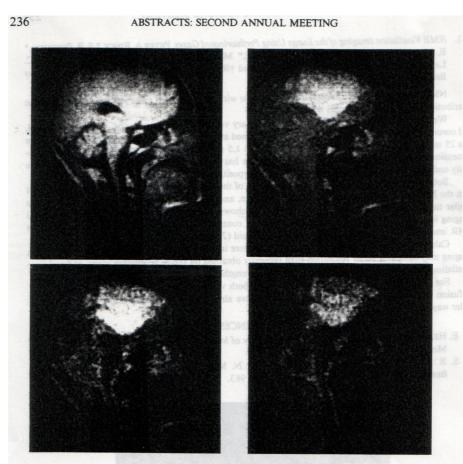

FIG. 1. Four images of a CPMG spin-echo pulse sequence. Recurrence of an astrocytoma after 5 years with large edema.

 Modified Spin-Echo Sequence in Tumor Diagnosis. Peter A. RINCK, GERNOT BIELKE, AND MICHAEL MEVES, Deutsche Klinik für Diagnostik, NMR Imaging Group, P.O. Box 2149, D 6200 Wiesbaden 1, West Germany.

The Carr-Purcell pulse sequence with the Meiboom-Gill modification represents an enlarged spinecho pulse mode for calculating T_2 -dependent images and thus leads to a differentiated T_2 analysis.

In our NMR imaging equipment 24 echoes are detected with a time difference of 12 msec. Either 24 single images can be calculated from the data received or several echoes can be added to one image to improve signal-to-noise ratio.

All data is obtained within a single-exposure data acquisition and processing ranges around 4.5 min. Due to the slice selection technique individual pixels in any image of the series can be directly compared.

The procedure offers several advantages: First, the T_2 behavior can easily be studied because the T_2 decay can be shown in a movie loop; then areas with a pathological T_2 can be clearly located and delineated; and finally T_2 itself can be calculated with high precision.

Clinical studies of brain tumors with the CPMG spin-echo mode especially facilitates the differentiation of the tumor itself, necrosis, and brain edema.